SPINAL INSTABILITY NEOPLASMA SCORE (SINS) – GRAPHICAL TABLE

SINS 0-6: “STABILITY” | SINS 7-12: “POSSIBLE INSTABILITY” | SINS 13-18: “INSTABILITY”



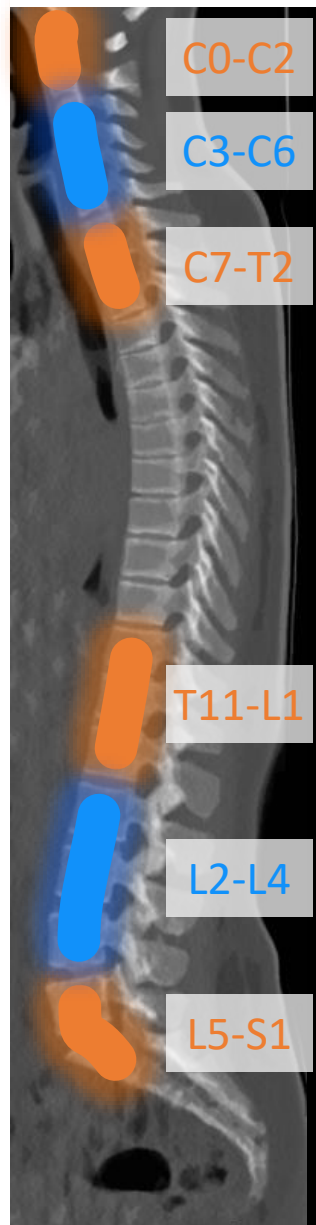

Score	4	3	2	1	0
Location		Junctional C0-C2, C7-T2, T11-L1, L5-S1	Mobile spine C3-C6, L2-L4	Semi-rigid T3-T10	Rigid S2-S5
Pain		Yes (relief with recumbency and/or pain with movement/loading of spine)		No (occasional pain but not mechanical)	Pain free lesion
Bone lesion			Lytic 	 Mixed lytic/blastic 	 Blastic 

Radiographic spinal alignment	Subluxation / translation 		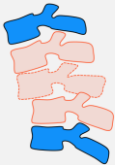 De novo deformity Kyphosis/scoliosis 		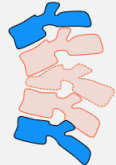 Normal alignment 
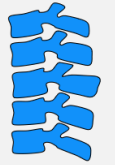

Vertebral body collapse		>50% collapse 	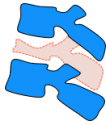 <50% collapse 	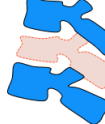 No collapse, >50% body involved 	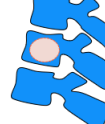 None 

Posterolateral involvement of the spinal elements		Bilateral 		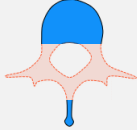 Unilateral 	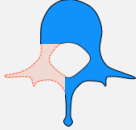 None 